

# Common Skin Infections in Athletes

These pictures are presented to provide general information about skin lesions that may be incompatible with competition. They are not meant to guide diagnostic decisions and are not an exhaustive demonstration of all infectious lesions or of all possible variations in appearance. Diagnosis of skin lesion should only be performed by appropriately licensed medical professionals.



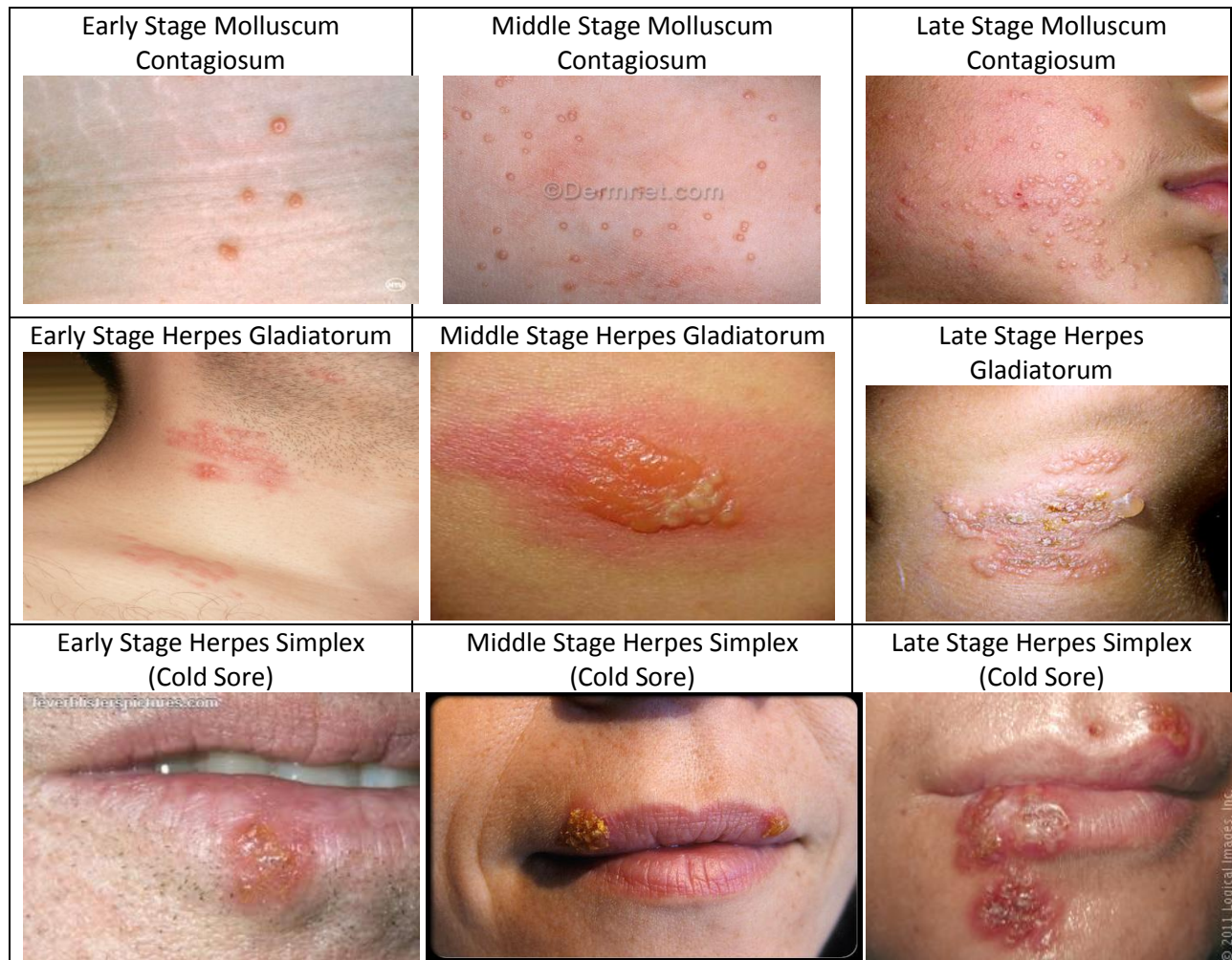

<p>Early Stage Herpes Zoster (Shingles)</p>  <p>Herpes Zoster (Shingles)</p>	<p>Middle Stage Herpes Zoster (Shingles)</p> 	<p>Late stage Herpes Zoster (Shingles)</p> 
<p>Early Stage Ringworm</p> 	<p>Middle Stage Ringworm</p> 	<p>Late Stage Ringworm</p> 
<p>Early Stage Staph Infection</p>  <p>From Jen M BadSpiderBites.com</p>	<p>Middle Stage Staph Infection</p> 	<p>Late Stage Staph Infection</p>  <p>By Dede BadSpiderBites.com</p>
<p>Early Stage Impetigo</p> 	<p>Middle Stage Impetigo</p> 	<p>Late Stage Impetigo</p> 